

# Summaries

UJ | SCHOOL OF MED

## Anatomy



Done by: Asma

Shoushi

Corrected ★

020



النادي الطلابي  
كلية الطب



# Bones of the upper limb

## Shoulder Girdle

### Clavicle

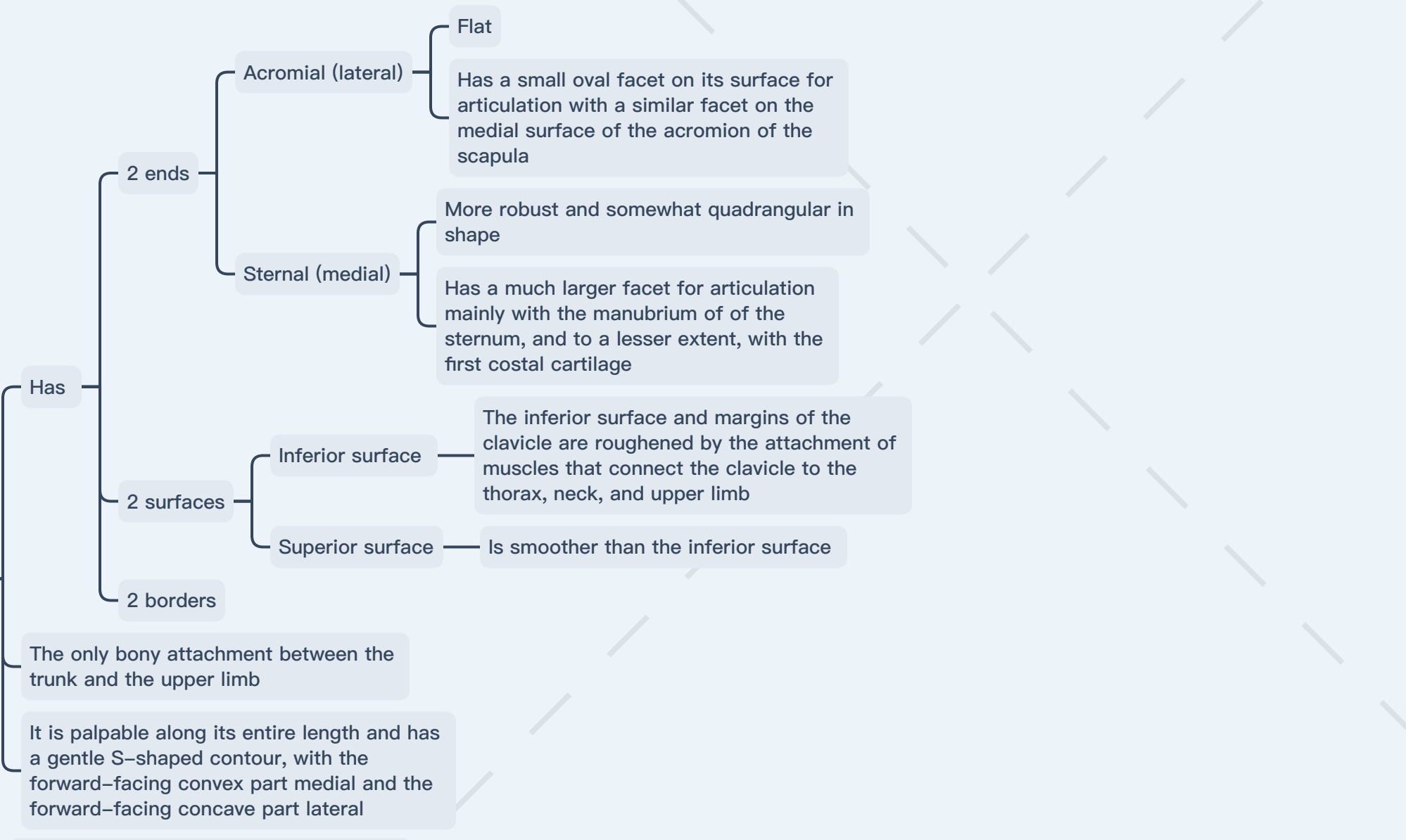

### Scapula

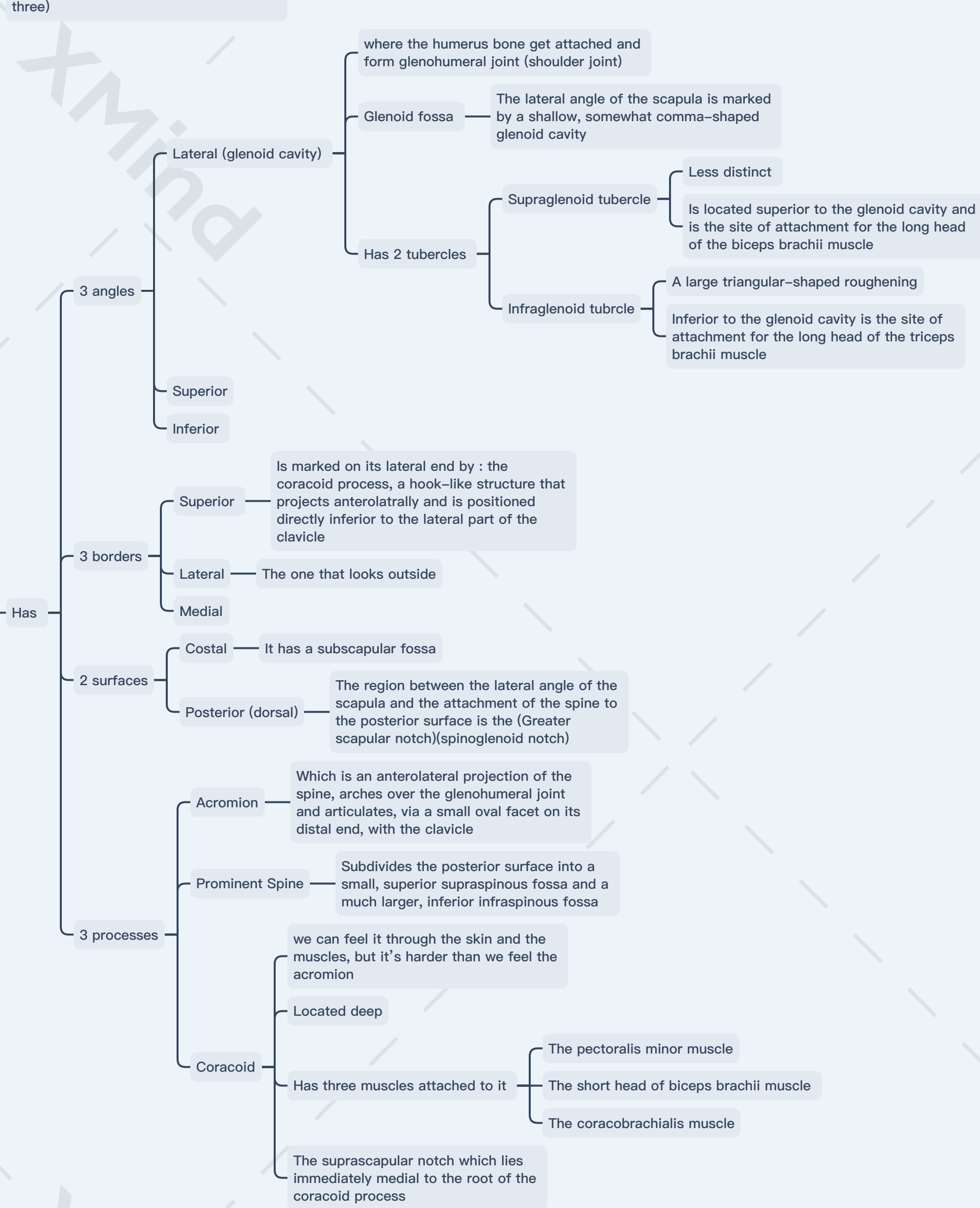

## Humerus

### The proximal humerus



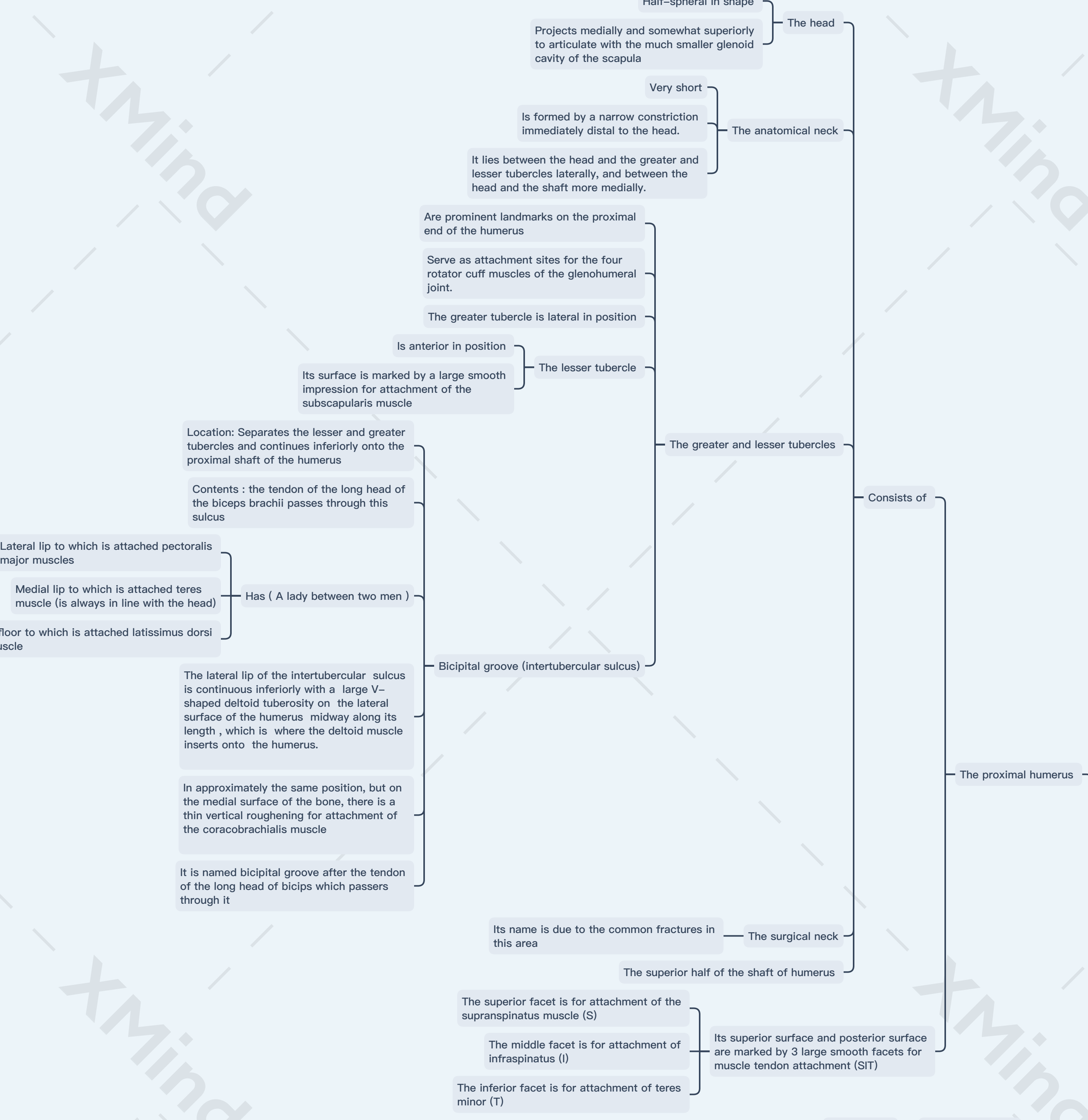

### Shaft



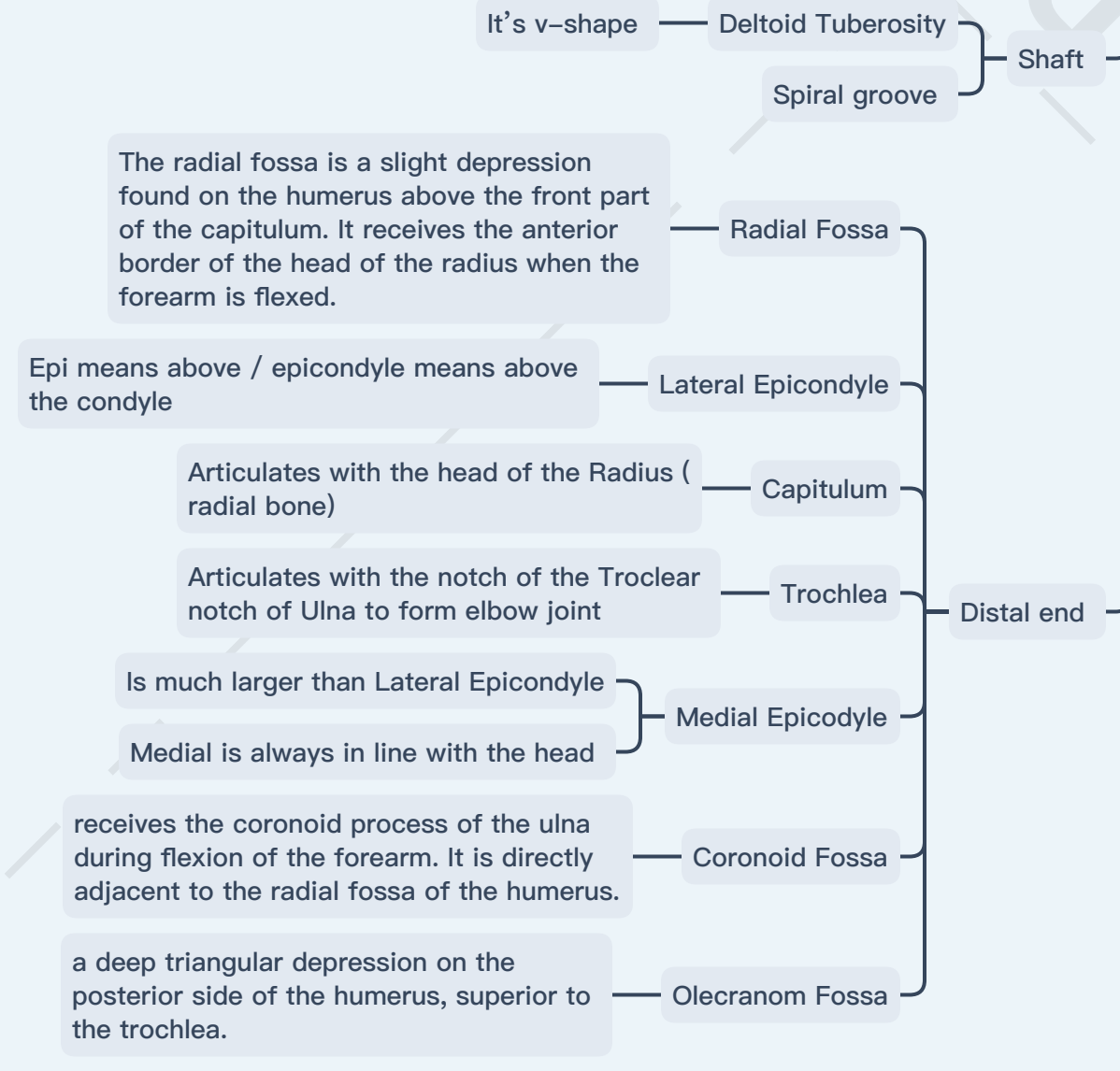

### Distal end